PRESSURE SORE DATA COLLECTION SKIN ASSESSMENT TOOL

Name:	

DATE OF OBSERVATION:	Skin Temperature:	Tissue consistency:	Sensation:	

(MM/DD/YEAR) ASSESSMENT SITE* SKIN CONDITION Size **Depth** Stage Back of head 1) 2) Right ear 3) Left ear 4) Right scapula 5) Left scapula Right elbow 6) Left elbow 7) 8) Vertebrae (upper-mid) 9) Sacrum 10) Coccyx 11) Right iliac crest 12) Left iliac crest Right trochanter (hip) 13) 14) Left trochanter (hip) 15) Right ischial tuberosity 16) Left ischial tuberosicy 17) Right thigh 18) Left thigh 19) Right knee 20) Left knee 21) Right lower leg 22) Left lower leg 23) Right ankle (inner/outer) 24) Left ankle (inner/outer) 25) Right heel 26) Left heel 27) Right toe(s) 28) Left toe(s)

* Assess and record each site each observation time. Mark site(s) on figure below.



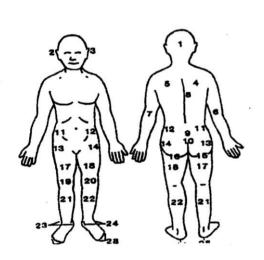

Outreach Services of Indiana, Revised 9-22-09

29) Other (specify)

- Stage 1 Intact skin with non-blanchable redness of a localized area usually over a bony prominence. Darkly pigmented skin may not have visible blanching; its color may differ from the surrounding area.
- Stage 2 Partial thickness loss of dermis presenting as a shallow open ulcer with a red pink wound bed, without slough. May also present as an intact or open/ruptured serum-filled blister.
- Stage 3 Full thickness tissue loss.

 Subcutaneous fat may be visible but bone, tendon or muscle are not exposed. Slough may be present but does not obscure the depth of tissue loss. May include undermining and tunneling.
- Stage 4 Full thickness tissue loss with exposed bone, tendon or muscle.

 Slough or eschar may be present on some parts of the wound bed. Often include undermining and tunneling.

Unstageable: See description on back

• Per National Pressure Ulcer Advisory Panel (2007, www.npuap.org)

Stage I:

Intact skin with non-blanchable redness of a localized area usually over a bony prominence. Darkly pigmented skin may not have visible blanching; its color may differ from the surrounding area.

Further description:

The area may be painful, firm, soft, warmer or cooler as compared to adjacent tissue. Stage I may be difficult to detect in individuals with dark skin tones. May indicate "at risk" persons (a heralding sign of risk)

Stage II:

Partial thickness loss of dermis presenting as a shallow open ulcer with a red pink wound bed, without slough. May also present as an intact or open/ruptured serum-filled blister.

Further description:

Presents as a shiny or dry shallow ulcer without slough or bruising.* This stage should not be used to describe skin tears, tape burns, perineal dermatitis, maceration or excoriation. *Bruising indicates suspected deep tissue injury

Stage III:

Full thickness tissue loss. Subcutaneous fat may be visible but bone, tendon or muscle are not exposed. Slough may be present but does not obscure the depth of tissue loss. May include undermining and tunneling.

Further description:

The depth of a stage III pressure ulcer varies by anatomical location. The bridge of the nose, ear, occiput and malleolus do not have subcutaneous tissue and stage III ulcers can be shallow. In contrast, areas of significant adiposity can develop extremely deep stage III pressure ulcers. Bone/tendon is not visible or directly palpable.

Stage IV:

Full thickness tissue loss with exposed bone, tendon or muscle. Slough or eschar may be present on some parts of the wound bed. Often include undermining and tunneling.

Further description:

The depth of a stage IV pressure ulcer varies by anatomical location. The bridge of the nose, ear, occiput and malleolus do not have subcutaneous tissue and these ulcers can be shallow. Stage IV ulcers can extend into muscle and/or supporting structures (e.g., fascia, tendon or joint capsule) making osteomyelitis possible. Exposed bone/tendon is visible or directly palpable.

Unstageable:

Full thickness tissue loss in which the base of the ulcer is covered by slough (yellow, tan, gray, green or brown) and/or eschar (tan, brown or black) in the wound bed.

Further description:

Until enough slough and/or eschar is removed to expose the base of the wound, the true depth, and therefore stage, cannot be determined. Stable (dry, adherent, intact without erythema or fluctuance) eschar on the heels serves as "the body's natural (biological) cover" and should not be removed.